A TBI (N = 40) < Control (N=17)



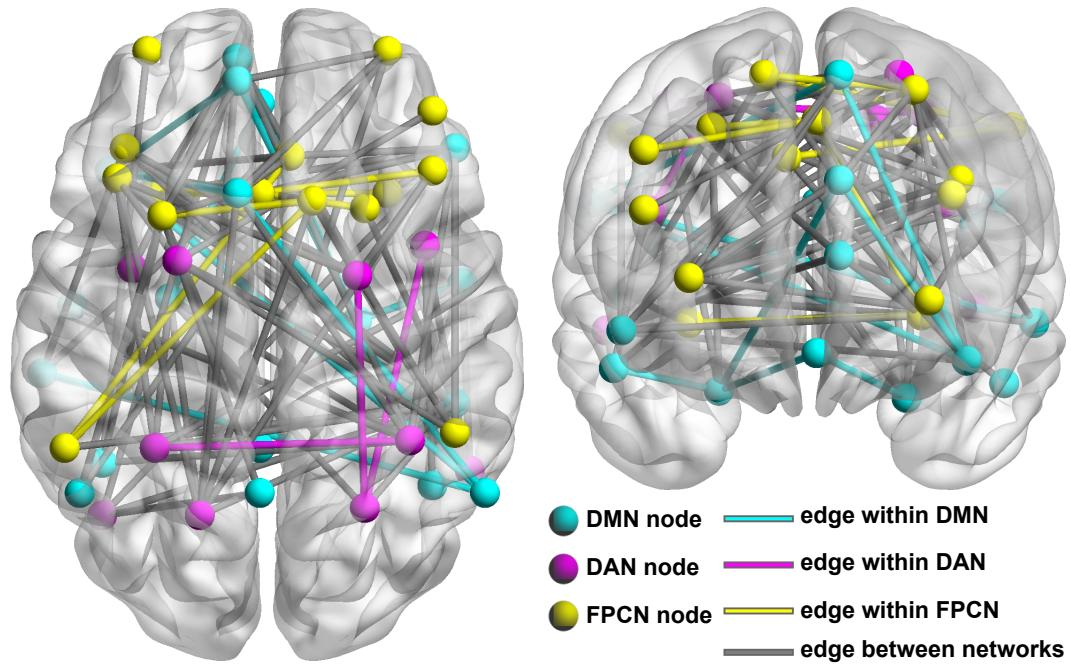

$|Z| > 1.96, p_{\text{NBS}} = 0.019$

B TBI (N = 40) < Control (N=17)



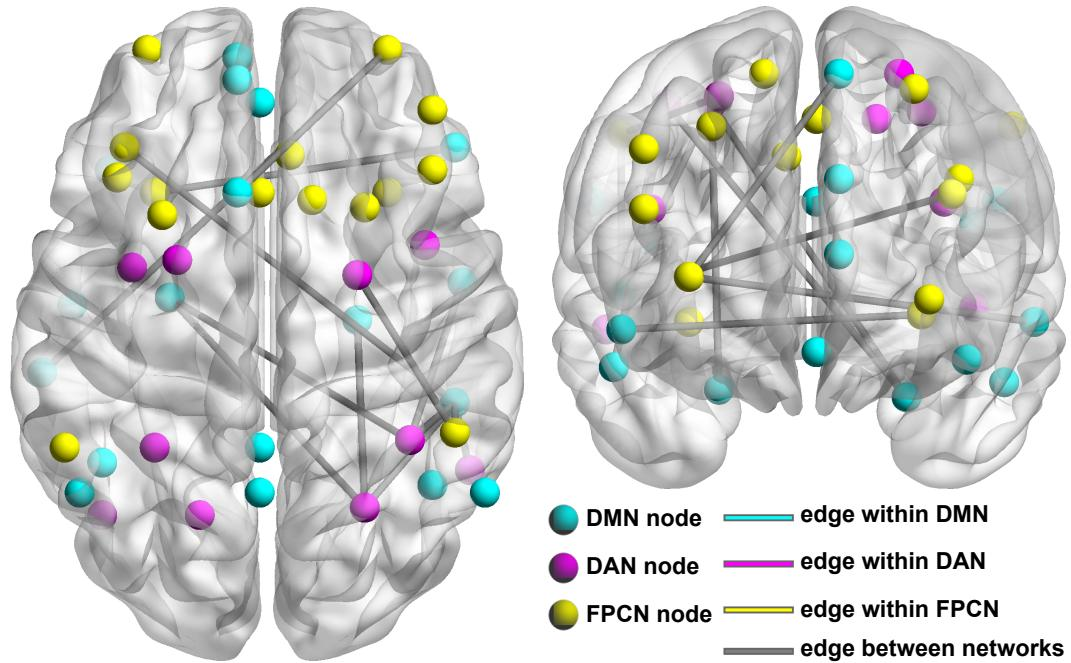

$|Z| > 2.81, p_{\text{NBS}} = 0.039$

Fig. S9. An anatomical view of reduced connectivity in TBI relative to the controls at $|Z|>1.96$ (A) and $|Z|>2.81$ (B). The left side is the left hemisphere.